

## An Uncommon Presentation of Brain Metastases in a Lung Cancer Patient

Lizza Hendriks, MD,\* Anne-Marie C. Dingemans, MD, PhD,\* Martin Lammens, MD, PhD,‡  
 Monique M. Anten, MD, PhD,§ Michel M. van den Heuvel, MD, PhD,|| and Linda A. Postma, MD, PhD†

Immunotherapy is a promising treatment option for non-small-cell lung cancer patients. Immunotherapy clinical trials include for example PD-(L)1 and CTLA4 blockers, but also activating interleukins (IL). The related adverse events are different from that of chemotherapy-based treatment and new lesions can be the result of so called pseudo-progression instead of real tumor progression.<sup>1,2</sup> Differentiation among progressive disease, pseudo-progression, and infectious disease can be challenging, as was the case for the patient described below.

This patient was diagnosed with metastasized non-small-cell lung cancer (adenocarcinoma). At diagnosis, magnetic resonance imaging (MRI) of the brain was normal. First-line treatment consisted of four cycles of chemotherapy (gemcitabin/cisplatin) resulting in a partial response. As a maintenance treatment, she was treated with the immunocytokine Selectikine (modified IL-2 [NHS-IL2]) in a phase I trial (NCT00879866).<sup>3</sup> After 2 months, she presented with nausea, vomiting, and an altered mental status. Brain MRI showed extensive supra- and infratentorial perivascular enhancement, with additional leptomeningeal enhancement at the brainstem and pineal gland (Fig. 1). Extracranially, new liver metastases were found. Differential diagnosis of the brain lesions consisted of brain metastases, an (opportunistic) infection or polyoma JC virus causing progressive multifocal leukoencephalopathy (PML) as part of an immune reconstitution syndrome (IRIS) due to the immunotherapy, and pseudoprogression. Serum viral serology and cerebrospinal fluid cultures for polyoma JC, HIV, toxoplasma, CMV, HSC, VZV, mycobacteria, cryptococcus, and yeasts were negative. Cerebrospinal fluid cytology showed malignant cells. After 3 weeks she died; brain obduction showed extensive adenocarcinoma metastases (Fig. 2). Additional staining did not show an intracranial immune response (no influx of B-cells, T-cells, or macrophages).

In this patient, MRI findings were not equivocal. Brain metastases are located mostly at the border of gray



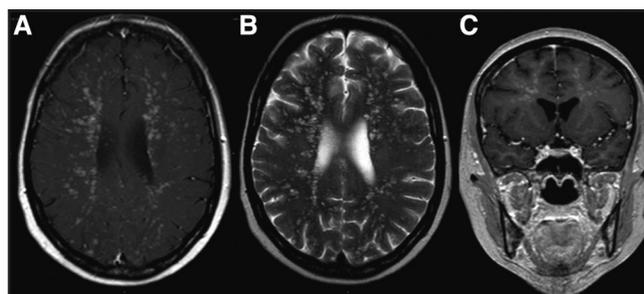

**FIGURE 1.** Brain MRI. Transverse T2-weighted images (A) and transverse (B) and coronal (C) contrast enhanced T1-weighted images show numerous punctiform hyperintense lesions at T2-weighted imaging, with enhancement after administration of gadolinium. The lesions follow a more or less curved pattern, consistent with perivascular distribution, without lesions at the gray-white matter interface.



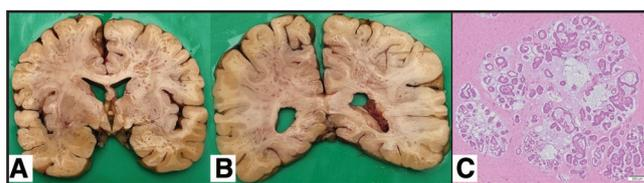

**FIGURE 2.** Brain autopsy. A and B, Macroscopic aspect of brain tissue show multiple millimetric nodules located along the perivascular spaces; (C) microscopy shows moderately differentiated tubuli with mucin-forming cylindrical cells, consistent with adenocarcinoma metastases.

and white matter and extensive perivascular enhancement is not a typical finding for brain metastases although some cases are described.<sup>4,5</sup> Brain MRI findings in PML-IRIS are consistent with the findings in our patient. Typical PML lesions

\*Department of Pulmonary Diseases, †Department of Radiology, Maastricht University Medical Center+, Maastricht, The Netherlands; ‡Department of Pathology, University Hospital Antwerpen, Antwerpen, Belgium; §Department of Neurology, Maastricht University Medical Center+, Maastricht, The Netherlands; and ||Department of Thoracic Oncology, Netherlands Cancer Institute-Antoni van Leeuwenhoek Hospital, Amsterdam, The Netherlands.

Disclosure: Michel M. van den Heuvel and Anne-Marie C. Dingemans participated in the clinical trial mentioned in this manuscript and the institutes received fee for the clinical trial (ClinicalTrials.gov NCT00879866). All other authors declare no conflict of interest.

Address for correspondence: Lizza Hendriks, Department of Pulmonary Diseases, Maastricht University Medical Center+, P.O. Box 5800, 6202 AZ, Maastricht, The Netherlands. E-mail: lizza.hendriks@mumc.nl

DOI: 10.1097/JTO.0000000000000602

Copyright © 2015 by the International Association for the Study of Lung Cancer

ISSN: 1556-0864/15/1011-1655

are diffuse, with variable size and shape, mainly subcortical located and hyperintensive in T2-weighted images. They are found almost exclusively in the white matter with sparing of the periventricular white matter.<sup>6</sup> Contrast enhancement can be seen in PML-IRIS due to local inflammation and breakdown of the blood–brain barrier.<sup>6</sup> PML-IRIS has been increasingly diagnosed in patients treated with immunomodulation when T-cell function is restored after removal of immunosuppression.<sup>7</sup>

In conclusion, miliary brain metastases are rare and remain a diagnostic challenge especially in the era of immunomodulation.

#### ACKNOWLEDGMENT

The authors thank K. Monkhorst, Department of pathology, Netherlands Cancer Institute-Antoni van Leeuwenhoek Hospital, Amsterdam, The Netherlands for the evaluation for an immune response in the brain obduction tissue.

#### REFERENCES

1. Fecher LA, Agarwala SS, Hodi FS, Weber JS. Ipilimumab and its toxicities: A multidisciplinary approach. *Oncologist* 2013;18:733–743.
2. Wolchok JD, Hoos A, O'Day S, et al. Guidelines for the evaluation of immune therapy activity in solid tumors: Immune-related response criteria. *Clin Cancer Res* 2009;15:7412–7420.
3. van den Heuvel MM, Verheij M, Boshuizen R, et al. NHS-IL2 combined with radiotherapy: Preclinical rationale and phase Ib trial results in metastatic non-small cell lung cancer following first-line chemotherapy. *J Transl Med* 2015;13:32.
4. Ruppert AM, Stankoff B, Lavolé A, Gounant V, Milleron B, Seilhean D. Miliary brain metastases in lung cancer. *J Clin Oncol* 2010;28:e714–e716.
5. Iguchi Y, Mano K, Goto Y, et al. Miliary brain metastases from adenocarcinoma of the lung: MR imaging findings with clinical and post-mortem histopathologic correlation. *Neuroradiology* 2007;49:35–39.
6. Sahraian MA, Radue EW, Eshaghi A, Besliu S, Minagar A. Progressive multifocal leukoencephalopathy: A review of the neuroimaging features and differential diagnosis. *Eur J Neurol* 2012;19:1060–1069.
7. Major EO. Progressive multifocal leukoencephalopathy in patients on immunomodulatory therapies. *Annu Rev Med* 2010;61:35–47.